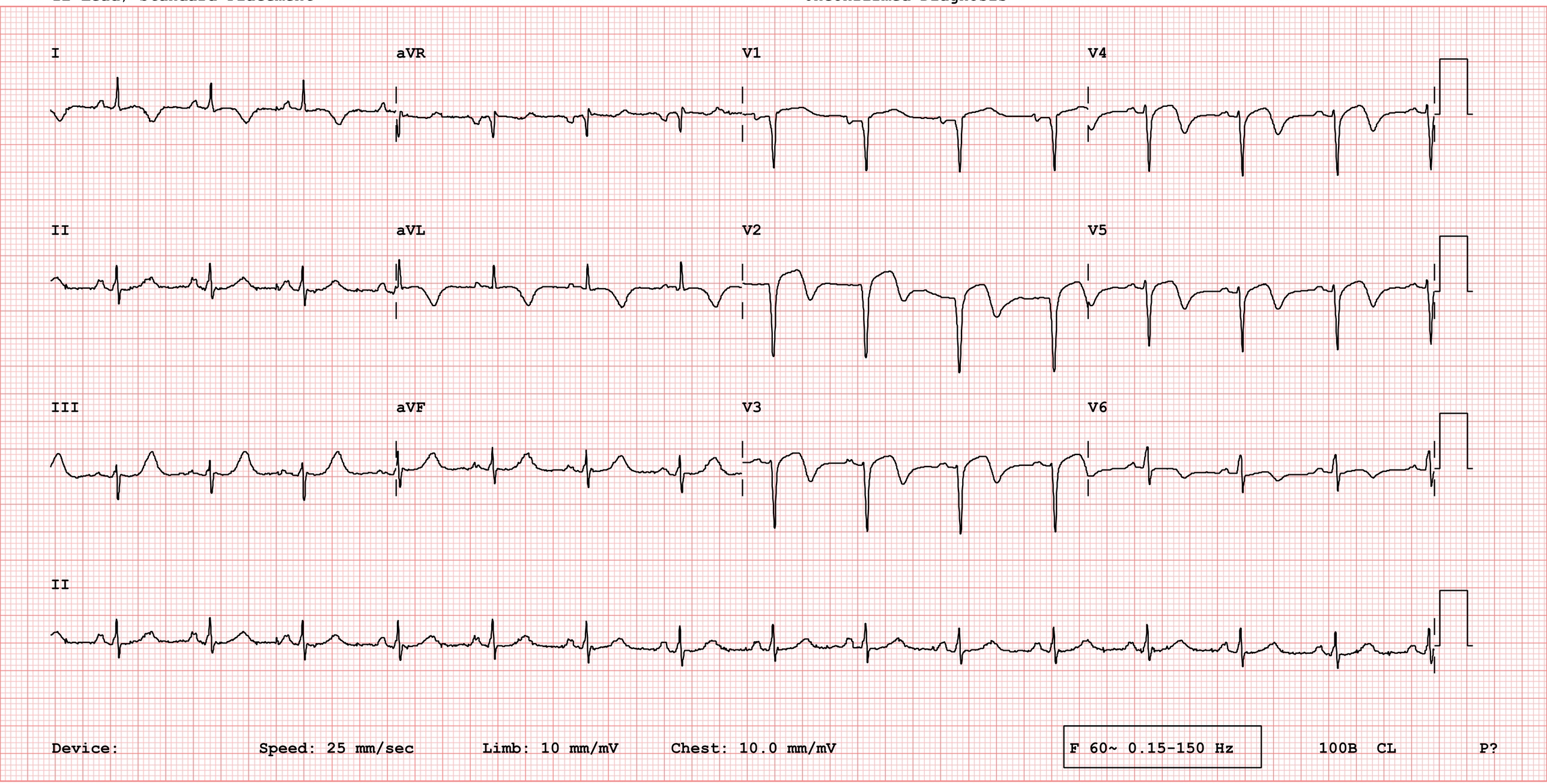
MATETI RAMULU 02/03/2021 19:03:36

58 Years Male SRINIVASA HEART CENTRE,HNK,WGL.

Rate	89	. SINUS RHYTHM	.....normal P axis, V-rate 50- 99
RR	674	. PROBABLE ANTEROSEPTAL INFARCT, RECENT	.....Q, ST>0.15mV, T neg, V1-V2
PR	136	. LATERAL LEADS ARE ALSO INVOLVED	.....lat Q or ST-T abnormalities
QRSD	84		
QT	391		
QTcB	476		
QTcF	446		
--AXIS--			
P	45		
QRS	25		
T	124		

- ABNORMAL ECG -

12 Lead; Standard Placement Unconfirmed Diagnosis



Device: Speed: 25 mm/sec Limb: 10 mm/mV Chest: 10.0 mm/mV F 60~ 0.15-150 Hz 100B CL P?